

Since January 2020 Elsevier has created a COVID-19 resource centre with free information in English and Mandarin on the novel coronavirus COVID-19. The COVID-19 resource centre is hosted on Elsevier Connect, the company's public news and information website.

Elsevier hereby grants permission to make all its COVID-19-related research that is available on the COVID-19 resource centre - including this research content - immediately available in PubMed Central and other publicly funded repositories, such as the WHO COVID database with rights for unrestricted research re-use and analyses in any form or by any means with acknowledgement of the original source. These permissions are granted for free by Elsevier for as long as the COVID-19 resource centre remains active.



## General Review

# Arterial Thrombosis in Coronavirus Disease 2019 Patients: A Rapid Systematic Review

Isaac Cheruiyot, Vincent Kipkorir, Brian Ngure, Musa Misiani, Jeremiah Munguti, and Julius Ogeng'o, Nairobi, Kenya

Background: Emerging evidence suggests that severe form of coronavirus disease 2019 (COVID-19) is mediated, in part, by a hypercoagulable state characterized by micro- and macro-vascular thrombotic angiopathy. Although venous thrombotic events in COVID-19 patients have been well described, data on arterial thrombosis (AT) in these patients is still limited. We, therefore, conducted a rapid systematic review of current scientific literature to identify and consolidate evidence of AT in COVID-19 patients.

Methods: A systematic search of literature was conducted between November 1, 2019, and June 9, 2020, on PubMed and China National Knowledge Infrastructure to identify potentially

Results: A total of 27 studies (5 cohort, 5 case series, and 17 case reports) describing arterial thrombotic events in 90 COVID-19 patients were included. The pooled incidence of AT in severe/critically ill intensive care unit-admitted COVID-19 patients across the 5 cohort studies was 4.4% (95% confidence interval 2.8-6.4). Most of the patients were male, elderly, and had comorbidities. AT was symptomatic in >95% of these patients and involved multiple arteries in approximately 18% of patients. The anatomical distribution of arterial thrombotic events was wide, occurring in limb arteries (39%), cerebral arteries (24%), great vessels (aorta, common iliac, common carotid, and brachiocephalic trunk; 19%), coronary arteries (9%), and superior mesenteric artery (8%). The mortality rate in these patients is approximately 20%.

Conclusions: AT occurs in approximately 4% of critically ill COVID-19 patients. It often presents symptomatically and can affect multiple arteries. Further investigation of the underlying mechanism of AT in COVID-19 would be needed to clarify possible therapeutic targets.

#### INTRODUCTION

Since the initial reports in late December 2019 in Wuhan, China, the coronavirus disease 2019 (COVID-19) has rapidly spread to other parts of the world and has been declared a public health emergency of international concern by the World Health Organization. As of June 9, 2020, the disease had spread to more than 203 countries and territories, with >7,039,918 confirmed cases and

>404,396 fatalities.<sup>2</sup> The clinical spectrum of COVID-19 spans from an

asymptomatic form to severe disease characterized by hypoxemic respiratory failure, septic shock, and multiorgan dysfunction (MOD) that require invasive mechanical ventilation and other forms of organ support in critical care units.<sup>3,4</sup> Emerging evidence suggests that these severe and critical forms of COVID-19 are mediated, in part, by a hypercoagulable state characterized by micro- and macro-vascular thrombotic angiopathy.<sup>5,6</sup> This

Ann Vasc Surg 2020; ■: 1-9

https://doi.org/10.1016/j.avsg.2020.08.087

© 2020 Elsevier Inc. All rights reserved.

Manuscript received: June 10, 2020; manuscript accepted: August 16, 2020; published online:

Statement of conflict of interest: None of the authors have any conflicts of interests with regard to this publication.

Funding: The author(s) received no financial support for the research, authorship, and/ or publication of this article.

Department of Human Anatomy, School of Medicine, University of Nairobi, Nairobi, Kenya.

Correspondence to: Isaac Cheruiyot, BS, School of Medicine, University of Nairobi, P.O Box 30197-00100, Nairobi, Kenya; E-mail: isaachmn@outlook.com

2 Cheruiyot et al. Annals of Vascular Surgery

hypothesis is supported by the laboratory profile seen in patients with severe COVID-19, typified by significant elevation in D-dimer, prothrombin, and fibrinogen levels. Furthermore, severe COVID-19 is associated with systemic hyperinflammation with elevated proinflammatory cytokines (tumor necrosis factor, interleukin [IL]-6, and IL-1β), which may contribute to the development of intravascular coagulopathies. In their recent report, Klok et al. reported a cumulative incidence of thrombotic complications of 49% in a cohort of critically ill COVID-19 Dutch patients who had received standard doses of thromboprophylaxis, further supporting the occurrence of thrombotic events. 11

Although there is a substantial pool of evidence of venous thrombotic and thromboembolic events in COVID-19 patients, <sup>5–8,11–14</sup> there are a few scattered reports on intra-arterial thrombosis (AT) in these patients. We, therefore, conducted a rapid systematic review of current scientific literature to identify and consolidate data on the incidence of AT in COVID-19 patients, age and sex distribution of these patients, as well as the clinical presentation, anatomical distribution, and outcomes of AT.

#### **METHODS**

A rapid systematic review of scientific literature was conducted to consolidate currently available evidence of arterial thrombotic complications in COVID-19 patients. Rapid reviews accelerate the process of evidence synthesis while maintaining a systematic approach.

## Literature Search Strategy

A comprehensive and systematic search of literature from November 1, 2019, to June 9, 2020, was conducted on the Medline (PubMed interface) and China National Knowledge Infrastructure to identify studies eligible for inclusion. The electronic search was carried out using the strategy as follows: (1) ((COVID-19) OR (SARS-CoV-2)) OR (2019nCoV), (2) (((((Arterial Thrombosis) OR (Thrombotic Complication)) OR (Limb Ischemia)) OR (Cerebral Ischemia)) OR (Myocardial Ischemia)) OR (Mesenteric Ischemia), (3) 1 AND 2. No language restriction was applied. When the articles were published by the same study group and there was an overlap of the search period, only the most recent article was included to avoid duplication of data. The PubMed function "related articles" was used to extend the search. Also, we searched major infectious disease, hematology, and general medicine journals reporting articles about COVID-19 infection to look for additional studies. We then performed handsearch of the bibliography of included studies to detect other potentially eligible investigations.

## **Eligibility Criteria**

The search results were screened by title and abstract, with those of potential relevance evaluated by full text. Studies were deemed eligible for inclusion if they fulfilled the following criteria: (1) were case reports/case series/cohort studies, (2) included patients with a reverse transcriptase polymerase chain reaction—confirmed COVID-19 diagnosis, (3) monitored the patients for the development of complications during the course of admission, and (4) reported clear extractable data on arterial thrombotic complications.

#### **Data Extraction**

Data extraction was conducted by 3 independent reviewers (I.C., V.K., and B.N.). For each study, the following information was extracted: the surname of the first author and the year of publication, the geographical region where the study was performed, the type of study (case report/case series/cohort), sample size, demographic characteristics, number of patients with arterial thrombotic complications, anatomical location of the thrombi, imaging modality used in the diagnosis of AT, concurrent venous thrombosis, and comorbidities and mortality in patients with AT. Any variances arising during this were resolved by a consensus.

## Synthesis of Findings

The synthesis of results was carried out in 2 steps. First, findings on all eligible studies reporting AT in COVID-19 patients were presented in the form of a summary of findings table (Table I) accompanied by a narrative description. Thereafter, a pooled analysis incorporating only cohort studies with sample >50 patients was conducted to estimate pooled incidence of AT in severe/critically ill intensive care unit (ICU)-admitted COVID-19 patients using the MetaXL (software version 5.3; EpiGear International Pty Ltd., Sunrise Beach, Australia). A random effects model was applied. The magnitude of heterogeneity among the included studies was assessed using the chi-squared test (Chi2) and I-squared statistic (I2). For the Chi2 test, a Cochrane's Q P value of <0.10 was considered significant. An I2 of <40% was considered not significant. In addition, a leave-one-out sensitivity analysis was performed

**Table I.** Characteristics of the included studies

Author	Country	Study design	Sample size	Patients with AT, n (%)	Demographic characteristics of patients with AT			Y 1 11.	Other		Mortality
					Age (years)	Male, n (%)	Anatomical location of the thrombi	Imaging modality used in the diagnosis of AT	concurrent thrombotic events	Comorbidities in patients with AT	rate in patients with AT
Andrea et al. <sup>12</sup>	Italy	Case Report	1	1	58	1 (100)	Lower limb (anterior and posterior tibial arteries)	Ultrasound	None	None	0 (0)
Ahmed et al. <sup>13</sup>	UK	Case report	1	1 (100)	29	0 (0)	CNS (basilar artery)	CT head	None	DM, RTA, asthma	1 (100)
Azouz et al. <sup>14</sup>	France	Case report	1	1 (100)	56	-	CNS (right MCA), aorta, and GIT (SMA)	CT scan	None	NR	0 (0)
Baldacini et al. <sup>15</sup>	France	Case report	1	1 (100)	62	0 (0)	CNS (left and right MCA, left ICA, BA, left PCA)	CT angiography	None	Acute myelogenous leukemia	1 (100)
De Brarry et al. <sup>16</sup>	France	Case report	1	1 (100)	79	0 (0)	Abdomen (SMA and jejunal artery)	CT abdomen	Portal vein thrombosis	None	1 (100)
Beccara et al. <sup>17</sup>	Italy	Case report	1	1 (100)	52	1 (100)	Abdomen (SMA)	CT abdomen	None	None	0 (0)
Bellosta et al. <sup>18</sup>	Italy	Case series	20	20 (100)	75 ± 9	18 (90)	Lower limb (infrainguinal 16; aortoiliac 3); upper limb 1	CT angiography	None	HTN, Afib, CKD, obesity, COPD, diabetes, and CAD	8 (40)
Fraisse et al. <sup>19</sup>	France	Cohort	92	6 (6.5)	62	-	CNS (2), heart (coronary 1), limb (2), abdomen (SMA 3)	Not reported	Pulmonary and deep venous thrombosis	HTN, Afib, CKD, COPD, diabetes	Not reported
Gaicomelli et al. <sup>20</sup>	Italy	Case report	1	1 (100)	67	1 (100)	Aortic graft thrombosis	Doppler ultrasound	None	Abdominal aortic aneurysm repair	1 (100)
Goldberg et al. <sup>21</sup>	USA	Case report	1	1 (100)	64	1 (100)	CNS (ICA)	CT head	None	Hypertension	1 (100)
Gomez- Arbelaez et al. <sup>22</sup>	Spain	Case series	4	4 (100)	50-76	3 (75)	Aortoiliac 2; CNS-1; aortic arch 1; thoracic aorta 1; common carotid 1	CT angiography	DVT, PE	HTN, dyslipidemia	1 (25)
Harari et al. <sup>23</sup>	USA	Case report	1	1 (100)	40	0 (0)	Heart (left coronary artery)	Coronary angiography	None	DM, HTN, hyperlipidemia, and schizophrenia	1 (100)
											(Continued)

Table I. Continued

Author	Country	Study design	Sample size	Patients with AT, n (%)	Demographic characteristics of patients with AT			Imaging modelity	Other		Mortality
					Age (years)	Male, n (%)	Anatomical location of the thrombi	Imaging modality used in the diagnosis of AT	concurrent thrombotic events	Comorbidities in patients with AT	rate in patients with AT
Helms et al. <sup>24</sup>	France	Cohort	150	4 (2.7)	-	-	CNS (cerebellar arteries) (2); lower limb (1); abdomen SMA (1)	MRI and CT	None	Cardiovascular disease, diabetes, chronic renal disease	Not reported
Kashi et al. <sup>25</sup>	France	Case series	7	7 (100)	64-82	4 (57)	Aorta (2); lower limb- Femoro-popliteal (5)	Color doppler duplex ultrasonography and/or CT angiography	VTE in 2 patients	DM, HTN, COPD, Afib, stroke, CKD	Not reported
Kaur et al. <sup>26</sup>	USA	Case report	1	1 (100)	71	1 (100)	Upper limb (right brachiocephalic and axillary artery)	CT angiography	None	DM	1 (100)
Klok et al. <sup>11</sup>	The CNS (5						Netherlands patients); peripheral arteries (2 patients)	Cohort Not reported	184 VTE	7 (3.8) Not reported	- Not reported
Le Barre et al. <sup>27</sup>	France	Case report	1	1 (100)	71	1(100)	Aorta	CT angiography	PE	None	0 (0)
Lodigiani et al. <sup>28</sup>	Italy	Cohort	362	ICU: 4 (8.3) General ward: 9 (2.9)	55-86	7 (70)	CNS (9 patients) and 4 (coronary arteries)	Not reported	VTE	DM, active smoking, HTN	2 (20)
Malentacchi et al. <sup>29</sup>	Italy	Case report	1	1 (100)	81	1 (100)	CNS (MCA)	CT angiography	Dural venous sinus thrombosis	Myasthenia gravis, leukemia, prostate cancer	1 (100)
Mestres et al. <sup>30</sup>	Spain	Case series	4	4 (100)	71	3 (75)	Lower limb: infrapopliteal (all distal veins in one leg [1 patient]; all distal veins in both legs [2 patients]; femoropopliteal [1 patient]), upper limb: radioulnar (1	CT angiography	VTE	Not reported	0 (0)

patient)

(0)	1 (50)	0 (0)	ot reported	1 (25)	(0)	0 (0)
0) 0	1	0	Not		0 (0)	0
HTN, osteopenia	None	HTN, DM	Not reported	COPD, DM, HTN	None	None
None	None	None	Not reported	None	None	None
CT angiography	CT angiography	Coronary angiography	Coronary angiography	Not reported	CT angiography	CT angiography
Aorta (descending thoracic and abdominal)	Lower limb (aortoiliac); upper limb (humeral artery)	Cardiac (left and right coronary arteries)	Heart (coronary artery)	Lower limb (iliac artery and infrainguinal arteries)	Left common carotid artery	Aortoiliac and SMA
(0) 0	2 (100)	1 (100)		1	1 (100)	1 (100)
99	37 and 53 2 (100)	59		53, 70, 72, 72	99	60 and 75 1 (100)
1 (100)	2 (100)	1 (100)	2 (3)	4 (100)	1 (100)	2 (100)
_	7	-	63	4	-	2
Case report	Case series	Case report	Cohort	Case series	Case	Case series
Canada	Italy	Spain	UK	Spain	France	UK
Nassabein et al.³¹	Perini et al. <sup>32</sup>	Rey et al. <sup>33</sup>	Thomas et al. <sup>34</sup>	Valdivia et al. <sup>35</sup>	Viguier et al.³6	Vulliamy et al. <sup>37</sup>

4fib, atrial fibrillation; BA, basilar artery; CKD, chronic kidney disease; CNS, central nervous system; COPD, chronic obstructive lung disease; CT, computed tomography; CVD, cardiovascular disease; DM, diabetes mellitus; GIT, gastrointestinal system; HTN, hypertension; ICA, internal carotid artery; LAD, left anterior descending artery; MCA, middle cerebral artery; PCA, posterior cerebral artery; RTA-renal tubular acidosis; SMA, superior mesenteric artery. to assess the robustness of the results and to further probe the sources of interstudy heterogeneity.

#### **RESULTS**

## **Study Identification**

The initial search produced 185 potentially relevant articles. After the removal of duplicates and primary screening, 85 articles were assessed by full text for eligibility in the meta-analysis. Of these, 58 were excluded because the primary and secondary outcomes of the study did not match that of this review. Thus, a total of 27 articles were included in this systematic review and meta-analysis (Fig. 1 and Table I).

#### **Characteristics of the Included Studies**

A total of 27 studies describing arterial thrombotic events in 90 COVID-19 patients were included.<sup>11–37</sup> The majority of the studies were from Europe (23 studies; France: 8, Italy: 7, Spain: 4, the United Kingdom: 3, and the Netherlands: 1), whereas the rest were from North America (the United States of America: 3 and Canada: 1). Of the included studies, 5 were cohort, 5 were case series, and the rest were case reports. Essential characteristics of the included are outlined in Table I.

#### **Data Synthesis**

*Incidence of AT*. Five cohort studies (n = 537 patients) reported data on the incidence of AT in severe/critically ill ICU-admitted COVID-19 patients, with the incidence ranging from  $2.7\%-8\%.^{11,19,24,28,34}$  The pooled incidence of AT across these 5 studies was 4.4% (95% confidence interval 2.8-6.4), with no interstudy heterogeneity observed (I2 = 0%, Cochran's Q = 3.908; P = 0.419; Fig. 2). No significant changes in the pooled incidence were observed in the leave-one-out sensitivity analysis.

Age and Sex Distribution of Patients with AT. The majority of the patients with arterial thrombotic events were male. The reported age of these patients ranged from 29 to 86 years. Across all case reports and case series, only 3 patients were aged <50 years. Although the cohort studies did not report the specific ages of AT patients, the median age of the whole cohort in all the 5 studies was >60 years.

*Comorbid Conditions in Patients with AT*. The majority of the AT patients had pre-existing conditions, such as hypertension, <sup>18,19,21,23,28,31</sup> cardiovascular disease, <sup>18–20,24</sup> atrial fibrillation, <sup>18,19,25</sup> chronic

6 Cheruiyot et al. Annals of Vascular Surgery

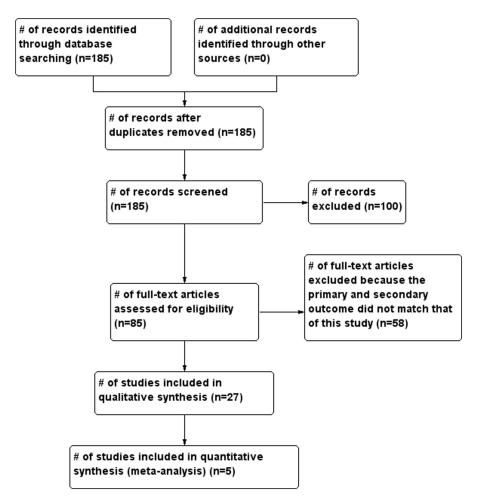

Fig. 1. PRISMA flowchart showing the flow of studies through the meta-analysis.

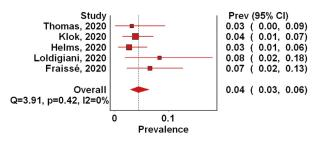

**Fig. 2.** Forest plot for the pooled incidence of arterial thrombosis in severe/critically ill COVID-19 patients.

kidney disease, <sup>18,19,25</sup> chronic obstructive lung disease, <sup>18,19,25,35</sup> obesity, <sup>18</sup> hyperlipidemia, <sup>22,23</sup> diabetes mellitus, <sup>13,18,19,23,24,28,35</sup> asthma, <sup>13</sup> leukemia, <sup>14,29</sup> and renal tubular acidosis. <sup>13</sup> Only 5 studies reported AT in patients with no comorbid conditions. <sup>12,16,17,27,32</sup>

Clinical Presentation of Patients with AT. AT was incidentally discovered in 2 patients.<sup>27,31</sup> It was

symptomatic in the rest, manifesting as acute limb ischemia, \(^{11,12,18,19,21,24-26,30,32,35,37}\) acute cerebral ischemia, \(^{11,13-15,19,21,22,24,28,29}\) acute mesenteric ischemia, \(^{14,16,17,19,24,37}\) and acute myocardial ischemia. \(^{19,23,33,34}\)

*Vascular Territory of AT*. AT occurred in native vessels in all but one patient, where it occurred in a prosthetic aortic graft.<sup>20</sup> Multiple arterial thrombi were observed in 16 patients (17.7%). The distribution of arterial thrombotic events in the 90 patients are as follows: the anatomical distribution of arterial thrombotic events was wide, occurring in limb arteries (39%), cerebral arteries (24%), great vessels (aorta, common iliac, common carotid, and brachiocephalic trunk; 19%), coronary arteries (9%), and superior mesenteric artery (8%; Table I).

Mortality in Patients with AT. Across the 21 case reports and case series that reported outcome data in AT patients, 10 of 52 patients (19.2%) died. Only one cohort study reported mortality

specifically in patients with AT, with the mortality rate being 20%.<sup>28</sup>

#### **DISCUSSION**

The literature reviewed in this article documents AT as a complication of COVID-19. Severe COVID-19 is characterized by among other features hypoxemic respiratory failure, septic shock, and MOD. Of these complications, intra-AT in severe acute respiratory syndrome coronavirus 2 (SARS-CoV-2) infections is scarcely documented.

The present study documents that AT develops in approximately 4.4% of severe/critically ill COVID-19 patients. The mechanisms of AT in these patients is still unclear. Emerging evidence suggests that COVID-19 is associated with endotheliitis, characterized histologically by diffuse endothelial damage and infiltration by inflammatory cells.<sup>38</sup> Damage to the endothelium could be as a result of direct viral infection, <sup>39,40</sup> which is facilitated by the overexpression of angiotensin-converting enzyme receptor 2, the receptor for cell entry of SARS-CoV-2, in endothelial cells. 41,42 COVID-19 is also associated with a hypercoagulable state, characterized by elevation of D-dimers, prothrombin, and fibrinogen, 7,8 with consequently reduced clot formation time and higher maximum clot firmness.43 The hyperviscosity is thought to be as a result of systemic extrapulmonary hyper inflammation and hypercytokinemia, which activate the coagulation cascade. 9,10 These 2 factors (endotheliitis and hypercoagulability), together with prolonged immobilization of critically ill COVID-19 patients complete the Virchow's triad, providing a plausible explanation for the mechanisms of AT. It is noteworthy that AT developed even in patients without gross evidence of atherosclerosis, 32 which is an established precursor for AT.

The majority of the patients with AT were elderly, which is consistent with the already well-established age-associated increase in the plasma concentration of coagulation factors such as fibrinogen, factors V, VII, VIII, and X, as well as the von Willebrand's factor. 44,45

Arterial thromboembolism in the general population commonly affects more males compared with females. This observation was similarly reflected in our analysis and has been explained by the differences in hormonal and genetic profiles of the 2 sexes the mones producing a favorable immune modulation. Furthermore, the prevalence and severity of COVID-19 has since been established to be higher in males than in females.

Most of the AT patients had pre-existing comorbidities, supporting the current evidence that preexisting chronic illnesses increase both the incidence and severity of COVID-19.50,51 A similar observation has been reported in pediatric populations where the presence of congenital cardiovascular disease predisposed affected children to severe human coronavirus infections.<sup>52</sup> Viral infections have been known to worsen pre-existing vasculitic conditions besides directly inducing both myocardial and vascular injury. 53-55 Vascular inflammation is an established precursor to the pathogenesis of AT.<sup>56</sup> Pre-existing cardiac diseases have been known to prejudice one to low-grade vascular inflammation, 56,57 which could be exacerbated by the SARS-CoV-2 infection and hence the enhanced prevalence of AT in these particularly predisposed individuals.

The varied presentation of AT in COVID-19 reveals the widespread arterial involvement reflected in our analysis. The nonuniform distribution in the involved arteries reveals that this was an acute thrombotic occlusion since, in acute states, there exist intraindividual regional differences in arterial thrombogenicity. <sup>58</sup>

Findings from this study suggest that the mortality rate in COVID-19 patients with AT could be around 20%, and this is mainly driven by the presence of end-organ injury as evidenced by the various acute ischemic events as recorded in our analysis.

Our study was limited by the small number of included studies, which were mainly case reports and case series. Larger well-designed studies are urgently needed to confirm these findings.

In conclusion, AT occurs in approximately 4% of critically ill COVID-19 patients. The majority of the patients are male, elderly, and have comorbid conditions. It often presents symptomatically and can affect multiple arteries. Further investigation of the underlying mechanism of AT in COVID-19 would be needed to clarify possible therapeutic targets.

#### REFERENCES

- World Health Organization (WHO). Statement-on-the-second-meeting-of-the-international-health-regulations-(2005)emergency-committee-regarding-the-outbreak-of-novel-coro navirus, https://www.who.int/news-room/detail/30-01-2020statement-on-the-second-meeting-of-the-international-healthregulations-(2005)-emergency-committee-regarding-the-outbreakof-novel-coronavirus-(2019-ncov. Accessed May 9, 2020.
- World Health Organization (WHO). Coronavirus disease 2019 (COVID-19) situation report — 144, https://www. who.int/docs/default-source/coronaviruse/situation-reports/

8 Cheruiyot et al. Annals of Vascular Surgery

- 20200609-covid-19-sitrep-141.pdf?sfvrsn=72fa1b16\_2; 2020. Accessed June 9, 2020.
- Hassan SA, Sheikh FN, Jamal S, et al. Coronavirus (COVID-19): a review of clinical features, diagnosis, and treatment. Cureus 2020;12.
- Di Gennaro F, Pizzol D, Marotta C, et al. Coronavirus diseases (COVID-19) current status and future perspectives: a narrative review. Int J Environ Res Public Health 2020;17: 2690
- Henry BM, Vikse J, Benoit S, et al. Hyperinflammation and derangement of renin-angiotensin-aldosterone system in COVID-19: a novel hypothesis for clinically suspected hypercoagulopathy and microvascular immunothrombosis. Clinica Chim Acta 2020;507:167-73.
- Spiezia L, Boscolo A, Poletto F, et al. COVID-19-related severe hypercoagulability in patients admitted to intensive care unit for acute respiratory failure. Thromb Haemost 2020;120:998–1000.
- Lippi G, Favaloro EJ. D-dimer is associated with severity of coronavirus disease 2019: a pooled analysis. Thromb Haemost 2020;120:876–8.
- 8. Henry BM, De Oliveira MH, Benoit S, et al. Hematologic, biochemical and immune biomarker abnormalities associated with severe illness and mortality in coronavirus disease 2019 (COVID-19): a meta-analysis. Clin Chem Lab Med (Cclm) 2020;58:1021–8.
- Mehta P, McAuley DF, Brown M, et al. COVID-19: consider cytokine storm syndromes and immunosuppression. The Lancet 2020;395:1033-4.
- McGonagle D, Sharif K, O'Regan A, et al. Interleukin-6 use in COVID-19 pneumonia related macrophage activation syndrome. Autoimmun Rev 2020;19:102537.
- 11. Klok FA, Kruip MJ, Van der Meer NJ, et al. Confirmation of the high cumulative incidence of thrombotic complications in critically ill ICU patients with COVID-19: an updated analysis. Thromb Res 2020;191:148–50.
- 12. Andrea V, Gianluca F, Rodolfo P, et al. Unheralded lower limb threatening ischemia in a COVID-19 patient. Int J Infect Dis 2020;96:590—2.
- Ahmed I, Azhar A, Eltaweel N, et al. First Covid-19 maternal mortality in the UK associated with thrombotic complications. Br J Haematol 2020;190:e37–8.
- 14. Azouz E, Yang S, Monnier-Cholley L, et al. Systemic arterial thrombosis and acute mesenteric ischemia in a patient with COVID-19. Intensive Care Med 2020;46:1464—5.
- Baldacini M, Pop R, Sattler L, et al. Concomitant hemorrhagic syndrome and recurrent extensive arterial thrombosis in a patient with COVID-19 and acute promyelocytic leukemia. Br J Haematol 2020;89:1054—6.
- 16. de Barry O, Mekki A, Diffre C, et al. Arterial and venous abdominal thrombosis in a 79-year-old woman with COVID-19 pneumonia. Radiol Case Rep 2020;15:1054—7.
- a Beccara L, Pacioni C, Ponton S, et al. Arterial mesenteric thrombosis as a complication of SARS-CoV-2 infection. Eur J Case Rep Intern Med 2020;7:001690.
- Bellosta R, Luzzani L, Natalini G, et al. Acute limb ischemia in patients with COVID-19 pneumonia. J Vasc Surg 2020 Apr. S0741521420310806.
- 19. Fraissé M, Logre E, Pajot O, et al. Thrombotic and hemorrhagic events in critically ill COVID-19 patients: a French monocenter retrospective study. Crit Care 2020;24:1–4.
- 20. Giacomelli E, Dorigo W, Fargion A, et al. Acute thrombosis of an aortic prosthetic graft in a patient with severe COVID-19—related pneumonia. Ann Vasc Surg 2020;66:8—10. S0890509620303666.

- Goldberg MF, Goldberg MF, Cerejo R, et al. Cerebrovascular disease in COVID-19. AJNR Am J Neuroradiol 2020 May 14. ainr;ainr.A6588v1.
- **22.** Gomez-Arbelaez D, Ibarra-Sanchez G, Garcia-Gutierrez A, et al. COVID-19-related aortic thrombosis: a report of four cases. Ann Vasc Surg 2020;67:10–3.
- 23. Harari R, Bangalore S, Chang E, et al. COVID -19 complicated by acute myocardial infarction with extensive thrombus burden and cardiogenic shock. Catheter Cardiovasc Interv 2020 May 19. ccd.28992.
- 24. CRICS TRIGGERSEP Group (Clinical Research in Intensive Care and Sepsis Trial Group for Global Evaluation and Research in Sepsis)Helms J, Tacquard C, Severac F, et al. High risk of thrombosis in patients with severe SARS-CoV-2 infection: a multicenter prospective cohort study. Intensive Care Med [Internet] [cited 2020 May 23]; Available from: http://link.springer.com/10.1007/s00134-020-06062-x. Accessed May 23, 2020; 2020 May 4.
- 25. Kashi M, Jacquin A, Dakhil B, et al. Severe arterial thrombosis associated with Covid-19 infection. Thromb Res 2020;192:75–7.
- Kaur P, Qaqa F, Ramahi A, et al. Acute upper limb ischemia in a patient with COVID-19. Hematology/Oncology and Stem Cell Therapy 2020 May. S1658387620300960.
- 27. Le Berre A, Marteau V, Emmerich J, et al. Concomitant acute aortic thrombosis and pulmonary embolism complicating COVID-19 pneumonia. Diagn Interv Imaging 2020;101:321–2.
- 28. Lodigiani C, Iapichino G, Carenzo L, et al. Venous and arterial thromboembolic complications in COVID-19 patients admitted to an academic hospital in Milan, Italy. Thromb Res 2020;191:9–14.
- **29.** Malentacchi M, Gned D, Angelino V, et al. Concomitant brain arterial and venous thrombosis in a COVID-19 patient. Eur J Neurol 2020;27:e38–9.
- **30.** Mestres G, Puigmacià R, Blanco C, et al. Risk of peripheral arterial thrombosis in COVID-19. J Vasc Surg 2020;72: 756–7. S0741521420310740.
- 31. Nassabein R, Routy B, Blais N, et al. Arterial thrombosis and coronavirus disease 2019 in a patient with cancer. Eur J Cancer 2020;134:1–2.
- **32.** Perini P, Nabulsi B, Massoni CB, et al. Acute limb ischaemia in two young, non-atherosclerotic patients with COVID-19. The Lancet 2020;395:1546.
- **33.** Rey JR, Valero SJ, Pinedo DP, et al. COVID-19 y trombosis simultánea en dos arterias coronarias. Rev Esp Cardiol 2020;73:676—8.
- Reyes Valdivia A, Gómez Olmos C, Ocaña Guaita J, et al. Cardiovascular examination should also include peripheral arterial evaluation for COVID-19 patients. J Vasc Surg 2020:72:758–60.
- 35. Thomas W, Varley J, Johnston A, et al. Thrombotic complications of patients admitted to intensive care with COVID-19 at a teaching hospital in the United Kingdom. Thromb Res 2020;191:76–7.
- Viguier A, Delamarre L, Duplantier J, et al. Acute ischemic stroke complicating common carotid artery thrombosis during a severe COVID-19 infection. J Neuroradiology 2020;47: 303–4
- **37.** Vulliamy P, Jacob S, Davenport RA. Acute aorto-iliac and mesenteric arterial thromboses as presenting features of COVID-19. Br J Haematol 2020;189:1053—4.
- **38.** Merad M, Martin JC. Pathological inflammation in patients with COVID-19: a key role for monocytes and macrophages. Nat Rev Immunol 2020;20:355–62.

- **39.** Varga Z, Flammer AJ, Steiger P, et al. Endothelial cell infection and endotheliitis in COVID-19. The Lancet 2020;395: 1417–8.
- **40**. Teuwen LA, Geldhof V, Pasut A, et al. COVID-19: the vasculature unleashed. Nat Rev Immunol 2020;20:389–91.
- **41.** Watanabe T, Barker TA, Berk BC. Angiotensin II and the endothelium: diverse signals and effects. Hypertension 2005;45:163–9.
- **42.** Lovren F, Pan Y, Quan A, et al. Angiotensin converting enzyme-2 confers endothelial protection and attenuates atherosclerosis. Am J Physiology-Heart Circulatory Physiol 2008;295:H1377—84.
- 43. Panigada M, Bottino N, Tagliabue P, Grasselli G, Novembrino C, Chantarangkul V, et al. Hypercoagulability of COVID-19 patients in intensive care unit. A Report of Thromboelastography Findings and Other Parameters of Hemostasis. J Thromb Haemost [Internet]. [cited 2020 May 24];n/a(n/a). Available from: https://onlinelibrary.wiley.com/doi/abs/10.1111/jth.14850. Accessed May 23, 2020.
- **44.** Favaloro EJ, Franchini M, Lippi G. Aging hemostasis: changes to laboratory markers of hemostasis as we age—a narrative review. InSeminars Thromb Hemost 2014;40: 621–33. Thieme Medical Publishers.
- **45.** Mari D, Ogliari G, Castaldi D, et al. Hemostasis and ageing. Immun Ageing 2008;5:12.
- **46.** Lansky AJ, Ng VG, Maehara A, et al. Gender and the extent of coronary atherosclerosis, plaque composition, and clinical outcomes in acute coronary syndromes. JACC Cardiovasc Imaging 2012;5(3 Suppl):S62–72.
- **47.** Man JJ, Beckman JA, Jaffe IZ. Sex as a biological variable in atherosclerosis. Circ Res 2020;126:1297—319.
- **48.** Fairweather D. Sex differences in inflammation during atherosclerosis. Clin Med Insights Cardiol 2014;8(Suppl 3):49–59.
- 49. Meng Y, Wu P, Lu W, et al. Sex-specific clinical characteristics and prognosis of coronavirus disease-19 infection in Wuhan, China: a retrospective study of 168 severe patients. PLoS Pathog [Internet]. 2020 Apr 28 [cited 2020 May

- 24];16(4). Available from: https://www.ncbi.nlm.nih.gov/pmc/articles/PMC7209966/. Accessed May 23, 2020.
- 50. Zhao M, Wang M, Zhang J, et al. Advances in the relationship between coronavirus infection and cardiovascular diseases. Biomed Pharmacother [Internet]. 2020 May 13 [cited 2020 May 24]. Available from: https://www.ncbi.nlm.nih.gov/pmc/articles/PMC7218375/. Accessed May 23, 2020
- 51. Du R-H, Liang L-R, Yang C-Q, et al. Predictors of mortality for patients with COVID-19 pneumonia caused by SARS-CoV-2: a prospective cohort study. Eur Respir J 2020;55:1–8.
- **52.** Kuypers J, Martin ET, Heugel J, et al. Clinical disease in children associated with newly described coronavirus subtypes. Pediatrics 2007;119:e70–6.
- 53. Varghese L, Zachariah P, Vargas C, et al. Epidemiology and clinical features of human coronaviruses in the pediatric population. J Pediatr Infect Dis Soc 2018;7:151–8.
- 54. Kim GB, Park S, Kwon BS, et al. Evaluation of the temporal association between Kawasaki disease and viral infections in South Korea. Korean Circ J 2014;44:250–4.
- 55. Boukhris M, Hillani A, Moroni F, et al. Cardiovascular implications of the COVID-19 pandemic: a global perspective. Can J Cardiol [Internet]. 2020 May 16 [cited 2020 May 24]. Available from: https://www.ncbi.nlm.nih.gov/pmc/articles/PMC7229739/. Accessed May 23, 2020.
- Mozos I, Malainer C, Horbańczuk J, et al. Inflammatory markers for arterial stiffness in cardiovascular diseases. Front Immunol [Internet]. 2017 Aug 31 [cited 2020 May 24];8.
   Available from: https://www.ncbi.nlm.nih.gov/pmc/ articles/PMC5583158/. Accessed May 23, 2020.
- 57. Golia E, Limongelli G, Natale F, et al. Inflammation and cardiovascular disease: from pathogenesis to therapeutic target. Curr Atheroscler Rep 2014;16:435.
- Krzysztof K, Erzsebet K, Fass David N, et al. Influence of anatomical location on arterial thrombosis. Arterioscler Thromb Vasc Biol 2002;22:342-7.